# CME Monograph

VISIT HTTPS://TINYURL.COM/DRYEYECASES FOR ONLINE TESTING AND INSTANT CME CERTIFICATE.

CONTEMPORARY CASE DISCUSSIONS

# **IMPROVING OUTCOMES OF DRY EYE DISEASE Through Better Diagnosis and Management**

Proceedings from a CME symposium held on November 13, 2017, in New Orleans, Louisiana

**ORIGINAL RELEASE:** April 1, 2018 EXPIRATION: April 30, 2019

This continuing medical education activity is jointly provided by New York Eye and Ear Infirmary of Mount Sinai and MedEdicus LLC.





This continuing medical education activity is supported through an unrestricted educational grant from Shire.



EDWARD J. HOLLAND, MD (CHAIR) **KENNETH A. BECKMAN, MD, FACS** PREEYA K. GUPTA, MD CHRISTOPHER E. STARR, MD, FACS ELIZABETH YEU, MD



## 💻 Faculty 💻

# EDWARD J. HOLLAND, MD (CHAIR)

Professor of Clinical Ophthalmology University of Cincinnati Director, Cornea Services Cincinnati Eye Institute Cincinnati, Ohio

#### **KENNETH A. BECKMAN, MD, FACS**

Clinical Assistant Professor of Ophthalmology Ohio State University Columbus, Ohio Director of Corneal Surgery Comprehensive Eye Care of Central Ohio Westerville, Ohio

#### PREEYA K. GUPTA, MD

Associate Professor of Ophthalmology Cornea & Refractive Surgery Duke University Eye Center Durham, North Carolina

#### CHRISTOPHER E. STARR, MD, FACS

Associate Professor of Ophthalmology Director, Cornea Fellowship Program Director, Refractive Surgery Service Director, Ophthalmic Education Weill Cornell Medicine New York, New York

#### ELIZABETH YEU, MD

Assistant Professor of Ophthalmology Eastern Virginia Medical School Corneal, Cataract, and Refractive Surgeon Partner Virginia Eye Consultants Norfolk, Virginia

#### **CME Reviewer for New York Eye And Ear Infirmary** of Mount Sinai

#### PRITI BATTA, MD

Assistant Professor of Ophthalmology Icahn School of Medicine at Mount Sinai Director, Medical Student Education Assistant Director,

Comprehensive Ophthalmology Service New York Eye and Ear Infirmary of Mount Sinai

New York, New York



This CME activity is copyrighted to MedEdicus LLC ©2018. All rights reserved.

#### LEARNING METHOD AND MEDIUM

This educational activity consists of a supplement and ten (10) study questions. The participant should, in order, read the learning objectives contained at the beginning of this supplement, read the supplement, answer all questions in the post test, and complete the Activity Evaluation/Credit Request form. To receive credit for this activity, please follow the instructions provided on the post test and Activity Evaluation/Credit Request form. This educational activity should take a maximum of 1.0 hour to complete.

#### CONTENT SOURCE

This continuing medical education (CME) activity captures content from a CME symposium held on November 13, 2017. in New Orleans, Louisiana,

#### ACTIVITY DESCRIPTION

The goal of this activity is to help ophthalmologists keep current with developments in dry eye disease (DED) pathophysiology, new methods for diagnosis, and new treatment. Through case illustrations, management of a variety of patients will be discussed.

#### TARGET AUDIENCE

This educational activity is intended for ophthalmologists caring for patients with DED.

#### LEARNING OBJECTIVES

Upon completion of this activity, participants will be better able to:

- Review the prevalence of DED in different patient populations
- · Apply the appropriate diagnostic test for evaluating DED · Articulate the implications of inflammation in
- DED on treatment
- · Apply evidence-based treatment and guidelines for DED into practice

## ACCREDITATION STATEMENT

This activity has been planned and implemented in accordance with the accreditation requirements and policies of the Accreditation Council for Continuing Medical Education (ACCME) through the joint providership of New York Eye and Ear Infirmary of Mount Sinai and MedEdicus LLC. The New York Eye and Ear Infirmary of Mount Sinai is accredited by the ACCME to provide continuing medical education for physicians.



In July 2013, the Accreditation Council for Continuing Medical Education (ACCME) awarded New York Eye and Ear Infirmary of Mount Sinai "Accreditation with

Commendation," for six years as a provider of continuing medical education for physicians, the

highest accreditation status awarded by the ACCME.

#### AMA CREDIT DESIGNATION STATEMENT

The New York Eye and Ear Infirmary of Mount Sinai designates this enduring material for a maximum of 1.0 AMA PRA Category 1 Credit<sup>™</sup>. Physicians should claim only the credit commensurate with the extent of their participation in the activity.

#### **GRANTOR STATEMENT**

This continuing medical education activity is supported through an unrestricted educational grant from Shire.

#### DISCLOSURE POLICY STATEMENT

It is the policy of New York Eye and Ear Infirmary of Mount Sinai that the faculty and anyone in a position to control activity content disclose any real or apparent conflicts of interest relating to the topics of this educational activity, and also disclose discussions of unlabeled/unapproved uses of drugs or devices during their presentation(s). New York Eye and Ear Infirmary of Mount Sinai has established policies in place that will identify and resolve all conflicts of interest prior to this educational activity. Full disclosure of faculty/planners and their commercial relationships, if any, follows.

#### DISCLOSURES

Kenneth A. Beckman, MD, FACS, had a financial agreement or affiliation during the past year with the following commercial interests in the form of Royalty: Holbar Medical, Inc; Consultant/Advisory Board: Alcon; Allergan; Avedro, Inc; Bausch & Lomb Incorporated; Ocular Science; Omeros Corporation; Shire; and Sun Pharmaceutical Industries Ltd; Contracted Research: Icare USA; Kala Pharmaceuticals; and Refocus Group, Inc; Honoraria from promotional, advertising or non-CME services received directly from commercial interests or their Agents (eg, Speakers Bureaus): Alcon; Allergan; Avedro, Inc; Shire; and Sun Pharmaceutical Industries Ltd; Ownership Interest (Stock options, or other holdings, excluding diversified mutual funds): Rapid Pathogen Screening, Inc.

Preeya K. Gupta, MD, had a financial agreement or affiliation during the past year with the following commercial interests in the form of Consultant/Advisory Board: Alcon; Allergan; Aurea; Bio-Tissue; Johnson & Johnson Vision Care, Inc; NovaBay Pharmaceuticals, Inc; Ocular Science; Shire; TearLab Corporation; and TearScience.

Edward J. Holland, MD, had a financial agreement or affiliation during the past year with the following commercial interests in

the form of Consultant/Advisory Board: Alcon; Allergan; Kala Pharmaceuticals; Mati Therapeutics, Inc; Omeros Corporation; Physician Recommended Nutriceuticals; Senju Pharmaceutical Co, Ltd; Shire; TearLab Corporation; and TearScience; Contracted Research: Alcon; Allergan; Mati Therapeutics, Inc; Omeros Corporation; Physician Recommended Nutriceuticals; and Senju Pharmaceutical Co, Ltd; Honoraria from promotional, advertising or non-CME services received directly from commercial interests or their Agents (eg, Speakers Bureaus): Alcon: Allergan: Omeros Corporation: Seniu Pharmaceutical Co. Ltd; Shire; and TearScience.

Christopher E. Starr, MD, FACS, had a financial agreement or affiliation during the past year with the following commercial interests in the form of Consultant/Advisory Board: Alcon; Allergan; Bausch & Lomb Incorporated; BlephEx; Bruder Healthcare; InnoVision Labs, Inc; Rapid Pathogen Screening, Inc: Refocus Group, Inc: Shire: Sun Pharmaceutical Industries Ltd; and TearLab Corporation; Ownership Interest (Stock options, or other holdings, excluding diversified mutual funds): InnoVision Labs, Inc; and TearLab Corporation.

Elizabeth Yeu, MD, had a financial agreement or affiliation during the past year with the following commercial interests in the form of *Consultant/Advisory Board*: Abbott Medical Optics; Alcon; Allergan; Bausch & Lomb Incorporated; Bio-Tissue; iOptics; Ocular Science; Ocular Therapeutix, Inc; Shire; TearLab Corporation; TearScience; and Valeant; Honoraria from promotional, advertising or non-CME services received directly , from commercial interests or their Agents (eg, Speakers Bureaus): Abbott Medical Optics; Alcon; Allergan; and TearLab Corporation; Ownership Interest (Stock options, or other holdings, excluding diversified mutual funds): Modernizing Medicine; and Strathspey Crown.

#### NEW YORK EYE AND EAR INFIRMARY OF MOUNT SINAI PEER REVIEW DISCLOSURE

Priti Batta, MD, has no relevant commercial relationships to disclose.

#### EDITORIAL SUPPORT DISCLOSURES

Melissa Carter-Ozhan; Diane McArdle, PhD; Cynthia Tornallyay, RD, MBA, CHCP; Kimberly Corbin, CHCP; Barbara Aubel; and Michelle Ong have no relevant commercial relationships to disclose.

#### DISCLOSURE ATTESTATION

The contributing physicians and instructors listed above have attested to the following:

- 1) that the relationships/affiliations noted will not bias or otherwise influence their involvement in this activity;
- 2) that practice recommendations given relevant to the companies with whom they have relationships/affiliations will be supported by the best available evidence or, absent evidence, will be consistent with generally accepted medical practice; and
- 3) that all reasonable clinical alternatives will be discussed when making practice recommendations.

#### OFF-LABEL DISCUSSION

This CME activity includes discussion of unlabeled and/or investigative uses of drugs. Please refer to the official prescribing information for each drug discussed in this activity for FDA-approved dosing, indications, and warnings.

#### FOR DIGITAL EDITIONS

System Requirements:

- If you are viewing this activity online, please ensure the computer you are using meets the following requirements: • Operating System: Windows or Macintosh
- - Media Viewing Requirements: Flash Player or Adobe Reader
  - Supported Browsers: Microsoft Internet Explorer, Firefox, Google Chrome, Safari, and Opera
- A good Internet connection

#### NEW YORK EYE AND EAR INFIRMARY OF MOUNT SINAI PRIVACY & CONFIDENTIALITY POLICIES

http://www.nyee.edu/health-professionals/cme/enduring-activities

CME PROVIDER CONTACT INFORMATION

For questions about this activity, call 212-870-8127.

#### TO OBTAIN AMA PRA CATEGORY 1 CREDIT"

To obtain AMA PRA Category 1 Credit™ for this activity, read the material in its entirety and consult referenced sources as necessary. Please take this post test and evaluation online by going to https://tinyurl.com/dryeyecases. Upon passing, you will receive your certificate immediately. You must score 70% or higher to receive credit for this activity, and may take the test up to 2 times. Upon registering and successfully completing the post test, your certificate will be made available online and you can print it or file it.

#### DISCLAIMER

The views and opinions expressed in this educational activity are those of the faculty and do not necessarily represent the views of New York Eye and Ear Infirmary of Mount Sinai, MedEdicus LLC, Shire, EyeNet, or the American Academy of Ophthalmology.

# INTRODUCTION

Dry eye disease (DED) is a common and often chronic disease affecting the ocular surface. Although awareness of DED among clinicians has increased, its occurrence is still underrecognized. Dry eye disease can have a profound effect on a patient's quality of life and outcomes of cataract/refractive surgery. Severe DED is noted to have a negative effect on quality of life similar to that of dialysis or severe angina.<sup>1,2</sup> Mild-to-moderate forms of DED can interfere with everyday tasks, such as work performance, nighttime driving, enjoyment of outdoor activities, success with contact lens wear, and satisfaction with ocular surgery.<sup>3</sup> Clinical observations, clinical trial results, and the concept of a pathophysiologic model of the disease suggest that DED can be progressive.<sup>4-6</sup> The following activity reviews the prevalence, diagnosis, and treatment of DED as well as offers ways to improve disease outcomes through case studies and clinical pearls for the practicing clinician.

# PREVALENCE OF DRY EYE DISEASE: CURRENT AND FUTURE

#### EDWARD J. HOLLAND, MD

Dry eye disease affects approximately 344 million people globally and 20 million people in the United States.<sup>7</sup> Postmenopausal women currently constitute approximately 14 million people with DED in the United States, and this number is expected to surpass 15 million by 2021.<sup>7</sup> Approximately 3.7 million men aged > 65 years have DED, and this statistic is expected to reach more than 4.4 million by 2021. The prevalence of young adults (aged 21-49 years) with DED is approximately 14%.<sup>8</sup> In addition, given that 92% of eye care professionals suspecting that the use of modern digital devices contributes to dry eye symptoms,<sup>9</sup> the number of adults with DED can only be expected to increase. By 2030, 18% of the population will be aged > 65 years.<sup>10</sup> Aging baby boomers represent a large population at risk for dry eye prevalence over the next 20 years.<sup>11</sup>

Current and future prevalence data regarding several age populations demand that every eye care professional becomes a DED expert and warrants cooperation among all clinicians to provide a comprehensive and efficient approach to identify DED. The cases and related discussions described herein offer expert approaches to better manage DED.

# CASE 1: DIAGNOSING DRY EYE DISEASE – A PATIENT WITH CLASSIC DRY EYE SYMPTOMS FROM THE FILES OF ELIZABETH YEU, MD

A 50-year-old white female complains of tearing, more so in the right eye than in the left eye, as well as burning and mild itching. She has an ocular and medical history consistent with many years of soft contact lens wear. She has a history of ulcerative colitis that has been in remission for "a while." She takes minocycline 50 mg daily to treat facial rosacea, as prescribed by a dermatologist, in addition to oral valacyclovir, levothyroxine, and simvastatin. She has been treated previously by 2 other eye care clinicians for her ocular symptoms. Previous ophthalmic medications include erythromycin ointment; tobramycin/dexamethasone ointment; alcaftadine, 0.25%; cyclosporine, 5%; and loteprednol, 0.5%—none of which provided long-term relief.

# Discussion

No single diagnostic test is available to accurately diagnose DED, so employing several tests is more beneficial to the clinician. Three advanced diagnostic tests would be the most useful to employ for this patient. The point-of-care test to detect the presence of the inflammatory cytokine matrix metalloproteinase-9 (MMP-9) determines the presence of ocular surface inflammation.<sup>12</sup> Tear osmolarity testing analyzes the severity of dry eye and the stability of the tear film,<sup>13</sup> and meibomian gland imaging helps to examine the architecture of the meibomian glands.<sup>14</sup> With meibomian gland dysfunction (MGD) being present in up to 86% of patients with DED,<sup>15</sup> one may think that truncation or missing glands upon meibography is common in these patients. In fact, many meibomian glands are quite healthy in architecture, especially in patients with less-advanced disease. The correlation between gland structure and function is weak.<sup>16</sup> Coupling the meibography with tests to evaluate the quality of gland expression and the meibum itself provides a clearer understanding of the patient's meibomian gland function.

#### **Case Continued**

A meibography was performed, and the lids displayed minimal dropout and mild truncation and congestion (Figure 1). Overall, the damage was mild, and gland architecture was good. Standard Patient Evaluation of Eye Dryness score was 15. Tear osmolarity was outside normal range at 296 mOsm/L OD and 305 mOsm/L OS. The MMP-9 test was positive, more strongly so in the right eye than in the left eye. Conjunctivochalasis was present in the cornea; devitalization and fluorescein staining were not observed. Lid telangiectasia was minimal. On the basis of these and other examination findings (Table 1), the patient was diagnosed with epiphora, largely due to the aqueous form of DED, with a small component of MGD.

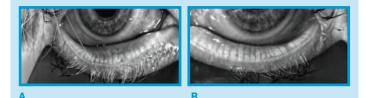

Figure 1. Meibomian gland architecture in left (A) and right (B) eyes Images courtesy of Elizabeth Yeu, MD

Table 1. Examination Findings

Test	Results
SPEED	15
Autoimmune panel	Rheumatoid factor: elevated ANA, SS-A, SS-B, and CRP: negative Sjögren panel: negative
Tear osmolarity	296 mOsm/L OD 305 mOsm/L OS
MMP-9	Positive: OD >> OS
Lids	Tear film: ½ normal height Meibum: mild thickening Telangiectasia: minimal
Conjunctiva	1-2+ conjunctivochalasis
Cornea	No corneal staining

# Abbreviations: ANA, antinuclear antibodies; CRP, C-reactive protein; MMP-9, matrix metalloproteinase-9; SPEED, Standard Patient Evaluation of Eye Dryness; SS-A, Sjögren-specific antibody A; SS-B, Sjögren-specific antibody B.

# Discussion

Patients with conjunctivochalasis often have symptoms that mimic DED or that magnify existing DED. Even if there are only minimal folds at the lid margin, further examination by pulling the lower lid down is important to determine if there is greater redundancy at the base of the conjunctival fornix and/or if there is a problem with functional outflow due to a distorted tear film across the lower lid margin. Examination of the upper lid is also important because it can be critical in diagnosing floppy eyelid syndrome, allergic conjunctivitis, superior limbic keratoconjunctivitis, or the presence of a foreign body. Further, superior limbic keratoconjunctivitis is often present in patients with conjunctivochalasis.<sup>17</sup>

Complete the CME Post Test online
https://tinvurl.com/drvevecases

The tear osmolarity is outside the "normal" range, with normal being defined as having a score of < 300 mOsm/L or < 8 U intereye difference.<sup>18,19</sup> A tear osmolarity in the normal range does not, however, mean that there is no ocular surface disease (OSD) present. Osmolarity tends to be lower in patients with epiphora.<sup>20</sup> In this patient, the treatment goal is to address the epiphora and the inflammation, as indicated by the positive MMP-9 test.

# **Case Continued**

The patient began an omega-3 fatty acid supplementation regimen. Also, a short, 3-week course of compounded, preservative-free dexamethasone, 0.025%, was administered with a 3-2-1 taper, and lifitegrast, 5%, was prescribed twice daily for both eyes because the positive MMP-9 test demonstrated the presence of inflammation. A preservative-free artificial tear drop was prescribed as needed. A follow-up visit occurred 6 weeks later, and the patient reported a 50% improvement in tearing, burning, redness, and itching. Tear osmolarity was 296 mOsm/L OD and 295 mOsm/L OS. Probe and irrigation of the punctae showed neither nasolacrimal duct obstruction nor stenosis in the lids. Continuation of daily omega-3 fatty acid supplementation and twice-daily lifitegrast, 5%, administration were prescribed. Future treatment considerations include thermal pulsation therapy to address the MGD and conjunctivochalasis repair and/or inferior punctoplasty of both eyelids if the epiphora persists.

# Discussion

A meta-analysis of randomized controlled trials found that omega-3 fatty acid supplementation improved tear break-up time (TBUT) and Schirmer test scores in patients with DED.<sup>21</sup> Ocular Surface Disease Index (OSDI) score, TBUT, and MMP-9 levels have been shown to improve in patients with DED and MGD receiving thermal pulsation therapy.<sup>22</sup> The inflammation associated with DED can be controlled with several topical treatment options: corticosteroids, cyclosporine, and lifitegrast. Corticosteroids inhibit the expression of proinflammatory molecules and promote expression of antiinflammatory molecules.<sup>23</sup> Long-term use of corticosteroids is not recommended because of side effects. Cyclosporine is indicated to increase tear production in patients whose tear production is presumed to be suppressed because of ocular inflammation associated with keratoconjunctivitis sicca.<sup>24</sup> Cyclosporine is available in a sterile, multidose, preservative-free solution that is administered twice daily. Lifitegrast is a lymphocyte functionassociated antigen-1 antagonist that acts to prevent T-cell activation, cytokine release, and migration and extravasation of new T cells into inflamed ocular surface tissues by interfering with lymphocyte function-associated antigen-1 binding to intercellular adhesion molecule 1.25 The 5% ophthalmic solution of lifitegrast was approved by the US Food and Drug Administration in June 2016 and by Health Canada in January 2018 for the treatment of the signs and symptoms of DED.<sup>26,27</sup>

Both cyclosporine and lifitegrast can effectively treat the inflammation associated with DED. In pivotal clinical trials, improvement, as evidenced by Schirmer test scores, was seen within 6 months of treatment with cyclosporine.<sup>28,29</sup> In 3 clinical trials evaluating lifitegrast, improvement was observed within 6 weeks after treatment initiation in all 3 trials and as early as 2 weeks in 2 of the trials.<sup>30-32</sup> Although the rapidity of treatment onset observed with lifitegrast may influence the prescribed treatment regimen for a patient with typical DED, it is important to note that the clinical trials for cyclosporine did not include assessments to determine if a similar rapid treatment response could be observed. Not all patients with DED will respond to lifitegrast. Some may already be on successful long-term therapy with cyclosporine and should therefore not be switched to another treatment.

A more severe form of DED that is due to multiple risk factors warrants a multimodal treatment approach that can include omega-3 fatty acid supplementation and a prescription anti-inflammatory agent.

# **CASE 2: THE UNHAPPY MULTIFOCAL PATIENT**

# FROM THE FILES OF PREEYA K. GUPTA, MD

A 65-year-old female was referred for a second opinion for blurry vision after cataract surgery performed 3 months prior. The cataract surgery was performed without complications and involved femtosecond laser arcuate incisions and the placement of a multifocal intraocular lens (IOL) in each eye. An Nd:YAG (neodymium:yttrium-aluminum-garnet) capsulotomy was performed in both eyes 8 weeks after the cataract surgery. She was only administering artificial tears twice daily in both eyes. Her uncorrected visual acuity was 20/25 and J1 in both eyes (Table 2). Some punctate corneal staining was present (Figure 2), and she had a slightly reduced TBUT and a positive MMP-9 test. The multifocal IOL was well centered in each eye.

Table 2. Examinatio	n Findings	
	UCDVA	20/25 OU
Vision	UCNVA	J1 OU
	MR	Plano-0.25 x 180 OU
	Corneal PEE Tr-1+ OU	Tr-1+ OU
	Multifocal intraocular lens	Well centered OU
Anterior segment	TBUT	6 s OD 7 s OS
	MMP-9	Positive
	Osmolarity	310 mOsm/L OD 320 mOsm/L OS
Posterior segment	Macular OCT	Normal

Abbreviations: MMP-9, matrix metalloproteinase-9; MR, manifest refraction; OCT, optical coherence tomography; PEE, punctate epithelial erosions; TBUT, tear break-up time; UCDVA, uncorrected distance visual acuity; UCNVA, uncorrected near visual acuity.

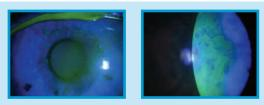

Figure 2. Punctate corneal staining of the cornea and break-up of fluorescein indicative of reduced tear break-up time Images courtesy of Preeya K. Gupta, MD

# Discussion

When a patient is unhappy with his/her vision after cataract surgery, multiple culprits can be considered during the differential diagnosis, including OSDs, cystoid macular edema, retinal diseases, residual refractive error, or complications with the IOL (Table 3). In this patient, cystoid macular edema is not likely because her vision is very good, and her multifocal IOLs are centered. On the other hand, DED is highly suspected, and this disease is, in general, significantly underdiagnosed prior to cataract surgery. In a study by Gupta and colleagues, DED signs were present in up to 82% of patients presenting for cataract evaluation, yet DED was diagnosed in only 28% of patients prior to surgery (P.K.G., unpublished data, 2018). In the Prospective Health Assessment of Cataract Patients' Ocular Surface (PHACO) study, which was designed to determine the incidence and severity of dry eye in patients being screened for cataract surgery, 62.9% of patients had a TBUT ≤ 5 seconds and 77% of patients had significant corneal staining, 50% of which was centrally located.<sup>33</sup>

The importance of evaluating patients for DED prior to cataract surgery cannot be minimized. Anecdotal evidence suggests that DED 
 Table 3. Diagnostic "Checklist" for the Unhappy Multifocal

 Intraocular Lens Patient

Ocular surface disease • Dry eye disease • Anterior basement membrane dystrophy • Salzmann nodules	/
Residual refractive error	
Retinal disease • Epiretinal membrane • Vitromacular traction • Cystoid macular edema	
Intraocular lens complication • Decentration	

is asymptomatic in many patients prior to surgery. After surgery, the disease only worsens. A retrospective study of 192 eyes of 96 patients with DED who had undergone phacoemulsification surgery revealed a worsening in fluorescein staining patterns and OSDI scores during the first 3 months after surgery.<sup>34</sup> After 3 months, however, the staining patterns and scores returned to their preoperative values, suggesting surgery may aggravate the signs and symptoms of DED, at least in the short term.

The surgical method may also affect DED signs and symptoms postoperatively. In a study comparing DED symptoms after femtosecond laser–assisted cataract surgery (FLACS) with those after conventional phacoemulsification, although both methods worsened DED, postoperative fluorescein staining at 1 day (P = .001), 1 week (P = .047), and 1 month (P = .025) and postoperative OSDI scores at 1 week (P = .014) were significantly higher among patients receiving FLACS.<sup>35</sup> In patients diagnosed with DED prior to surgery, staining was significantly worse 1 day (P = .016) and 1 month (P = .009) in those treated with FLACS surgery than in those undergoing conventional surgery.

Effective assessment of patients for DED prior to cataract surgery does not need to be complex or overly time consuming. Administering dry eye questionnaires and conducting point-of-care tests (Table 4) should be a part of the routine preoperative screening of patients seeking cataract surgery. Even asking questions about fluctuating vision and the use of artificial tears can indicate ocular surface issues that warrant more extensive testing for DED prior to surgery. Furthermore, the use of lissamine green staining may be preferred over fluorescein staining because the former is better at detecting early DED, which would not be revealed with the latter.<sup>36</sup> Fluorescein staining, however, provides the ability to measure TBUT and observe corneal staining.

 Table 4. Identifying Dry Eye Disease in the Cataract

 Surgery Patient

#### Screening

- Questionnaires: OSDI, SPEED, SANDE, DEQ-5
- Tear film diagnostics: osmolarity testing, topography, MMP-9 testing • Query patient to identify fluctuation in vision as the primary
- complaint

# Clinical Examination

- Meibomian glands: Assess oil quality and flow
- Conjunctiva: Look for staining with lissamine green or fluorescein
- Cornea: Look for punctate erosions, measure TBUT

Abbreviations: DEQ-5, Eye Questionnaire 5; MMP-9, matrix metalloproteinase-9; OSDI, Ocular Surface Disease Index; SANDE, Symptom Assessment in Dry Eye; SPEED, Standard Patient Evaluation of Eye Dryness; TBUT, tear break-up time.

### **Case Continued**

The patient was diagnosed with DED and was prescribed liftegrast, 5%, twice daily in both eyes because of the relatively quick treatment response observed with the drug and to address the inflammation on the ocular surface. She also received thermal pulsation therapy at that initial visit because she did have some dysfunctional meibomian glands. A follow-up visit was scheduled for 6 weeks later. At follow-up, her TBUT was 9 seconds OU and the MMP-9 test was negative. Osmolarity scores were 285 mOsm/L OD and 290 mOsm/L OS, and her uncorrected visual acuity was 20/20 OU. The patient reported that her vision was more stable and that she was less symptomatic.

### Discussion

This case highlights the need to diagnose and treat DED prior to cataract surgery to avoid patient dissatisfaction with the surgical outcome and further exacerbation of preexisting DED. Although surgery may need to be delayed to treat the ocular surface, treatment options are available to do so quickly and effectively. Thermal pulsation therapy can be done preoperatively and is effective in treating MGD and improving the tear film, such that more accurate biometry and keratometry can be achieved. When necessary, topical steroids can be used to treat inflammation as well; these agents often have a rapid onset of action.

Loteprednol, 0.5%, is indicated to treat inflammation postoperatively,<sup>37</sup> but is also useful preoperatively, especially if the lids are inflamed, and its ointment form is the only commercially available preservative-free corticosteroid on the market. As with most corticosteroids, patients should be monitored for increased intraocular pressure and increased risk of developing glaucoma. The addition of lifitegrast into our treatment options has allowed patients to achieve symptom relief as soon as within 2 weeks, making it an excellent option in the presurgical population needing optimization of the ocular surface.

# CASE 3: CATARACT SURGERY FOR THE PATIENT WITH MEIBOMIAN GLAND DYSFUNCTION

#### FROM THE FILES OF KENNETH A. BECKMAN, MD, FACS

A male patient was referred as a candidate for a toric IOL. He complained of blurred vision and difficulty reading that worsened by the end of the day, as well as dryness and irritation. He also experienced tearing and mattering of the lashes upon waking in both eyes. Slit-lamp examination revealed thickened meibomian secretions and plugging in both eyes. Debris was present in the tear film and on the lashes. Tear break-up time was rapid in both eyes. Topography revealed 3 diopters (D) of astigmatism at approximately 60° axis in the left eye (Figure 3A). Placido imaging of the left eye showed a divot in the mires (Figure 3B).





Figure 3. Topography of the left cornea reveals 3 diopters of irregular oblique astigmatism, with a "hotspot" at 60° (A). A corresponding divot can be seen in the mires in the Placido image of the left cornea (B). *Images courtesy of Kenneth A. Beckman, MD, FACS* 

Complete the CME Post Test online https://tinyurl.com/dryeyecases

# Discussion

The irregularities seen in the topography warrant further examination, even more so if a toric or presbyopic IOL is being recommended. They could be due to various types of OSD, including epithelial basement membrane dystrophy, to Salzmann nodules, scarring, or DED.

### **Case Continued**

The patient's cornea was normal. Manual expression of the meibomian glands revealed meibum that was thickened and cloudy. This suggests the problems presented were associated with lid margin disease. The patient was diagnosed with MGD and evaporative DED. Treatment included warm compresses and lid scrubs. The patient was instructed to use preservative-free artificial tears, and topical azithromycin ophthalmic solution, 1%, was prescribed twice daily for 2 days, and then at bedtime for 2 weeks. At the 2-week follow-up visit, improvements were seen in meibomian secretions, conjunctival and corneal staining, and TBUT. Topography revealed the disappearance of the hotspot, a decrease from 3 D to 0.5 D of astigmatism, and circular mires, with resolution of the divot (Figure 4). Surgery was scheduled to occur a few weeks later with an aspheric monofocal IOL.



**Figure 4.** After 2 weeks of treatment for meibomian gland dysfunction and dry eye disease, the astigmatism is significantly reduced, the hotspot is no longer seen (A), and the Placido image shows no irregularities of the mires (B)

Images courtesy of Kenneth A. Beckman, MD, FACS

# Discussion

In a small study of 21 patients diagnosed with blepharitis and randomized to receive either 2 weeks of warm compresses (5-10 minutes, bid; n = 11) or warm compresses plus topical azithromycin, 1% (1 drop bid for 2 days, then 1 drop qd for 12 days; n = 10), the group receiving the combination therapy demonstrated greater clinical benefit in meibomian gland plugging and secretions as well as eyelid redness compared with the group that applied only the compresses.<sup>38</sup> Such a combination regimen improved the findings in this case, so much so that implantation of a toric IOL was no longer an option. Once the OSD improved, it was evident that no significant corneal astigmatism was present and the findings on the initial topography were due to an abnormal tear film. In the absence of significant astigmatism, an aspheric monofocal IOL, rather than a toric IOL, was recommended. If improvement in both distance and near vision was a major goal, a multifocal IOL could also have been considered because the patient's symptoms improved rapidly. As a caveat with this option, the patient should be educated on the possibility of worsening DED symptoms after surgery if maintenance therapy is not continued. Nonadherence could lead to postoperative aberrations and visual disturbances that may be intolerable to the patient.

Regardless of the type of lens selected for cataract surgery, the risk of experiencing negative outcomes from performing surgery with a poor ocular surface is great. Not only is the risk of infections increased, the chances of having inaccurate IOL calulations<sup>39</sup> and postoperative abberations are increased.<sup>40,41</sup> Careful attention to a patient's complaints and history, detailed examination of the lid margin and tear film, review of multiple kerotometry (K) readings (eg, IOL master, topography, and manual K readings) for consistency, and ensuring that visual acuity is consistent with the cataract are all ways to determine if there is a problem with the ocular surface prior to surgery.

# CASE 4: A PATIENT WITH DRY EYE DISEASE SYMPTOMS BUT NORMAL TEAR OSMOLARITY

#### FROM THE FILES OF CHRISTOPHER E. STARR, MD, FACS

A 48-year-old healthy male has a history of intermittent foreign body sensation, fluctuating vision, dryness, redness, and rare itching. He was previously diagnosed with DED by another physician. Artificial tears and warm compresses provided no noticeable relief. Clinical examination revealed 1+ conjunctival injection, mild inferior punctate epithelial erosions, and a normal TBUT of 12 seconds. Tear osmolarity level was also normal in both eyes: 295 mOsm/L OD and 293 mOsm/L OS. MMP-9 test was positive. He was diagnosed with allergic conjunctivitis and treated with a topical antihistamine drop.

# Discussion

Despite having signs and symptoms associated with DED, a normal tear osmolarity level should raise suspicion of the accuracy of a DED diagnosis. A prospective study of 100 patients with a normal tear osmolarity level was conducted by Starr and colleagues to determine if a disorder other than DED would be diagnosed to explain the DED-like symptoms.<sup>42</sup> The majority of patients were diagnosed with either anterior blepharitis or allergic conjunctivitis (Figure 5). Although some patients (11%) had a history of DED, they were treated with cyclosporine, which normalized their osmolarity before mitigating their DED symptoms.

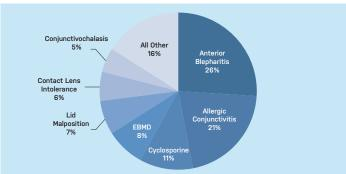

Figure 5. Alternative diagnoses among patients with dry eye disease–like symptoms but normal tear osmolarity

Abbreviation: EBMD, epithelial basement membrane dystrophy.

Adapted with permission from Brissette AR, Bohm KJ, Starr CE. The utility of a normal tear osmolarity test in symptomatic patients. Poster presented at: 8th International Conference of the Tear Film & Ocular Surface Society; September 7-10, 2016; Montpellier, France.

The symptoms of DED, conjunctivitis, and other OSDs largely overlap, and the presence of one condition does not preclude the coexistence of another.<sup>43</sup> Basing a diagnosis on symptoms alone is obviously difficult. Several point-of-care tests are available to accurately diagnose whether a patient has allergic conjuctivitis or DED. Tear immunoglobulin E testing detects the concentration of immunoglobulin E, a marker of allergic inflammation.<sup>44</sup> Such testing is useful to rule out DED and diagnose allergic conjunctivitis and its severity. Lactoferrin is a glycoprotein secreted by the lacrimal glands and is present in tears.<sup>45</sup> Low levels of lactoferrin is a diagnostic indicator of aqueous-deficient dry eye (ADDE) disease.<sup>46</sup> Lactoferrin testing can help distinguish between ADDE and evaporative DED.<sup>47</sup> Ocular allergy testing can also rule out or characterize allergic conjunctivitis from DED and other OSDs.<sup>48</sup>

# CASE 5: A THIRD OPINION ON CHRONIC DRY EYE DISEASE DIAGNOSIS

## FROM THE FILES OF CHRISTOPHER E. STARR, MD, FACS

A 52-year-old female sought a third opinion for symptoms of red, dry, and irritated eyes, present more in the left eye than in the right eye. Onset of symptoms reportedly began after the appearance of "cold sores" in the mouth, leading to an initial diagnosis of herpes keratitis. She was treated with valacyclovir, topical ganciclovir, artificial tears, corticosteroids, antibiotics, and tetrahydrozoline, all of which resulted in no improvement. A second opinion was sought and she was diagnosed with severe, chronic DED. Treatment included topical corticosteroids, artificial tears, and warm compresses. Still, her symptoms did not improve. A third opinion was sought.

Clinical examination revealed 1+ conjunctival injection and fine papillae in both eyes. Mild inferior PEEs were also present in both eyes. Tear lake, TBUT, meibography, and meibum expression were all normal. Tear osmolarity was normal (289 mOsm/L OD and 291 mOsm/L OS), but she had a positive MMP-9 test, more so in the left eye than in the right. Lids displayed floppiness and laxity, which prompted further questioning.

The patient revealed a history of sleep apnea, for which she used a continuous positive airway pressure (CPAP) machine. Although she changes positions throughout the night, she sleeps primarily on the left side, and she complained that she could feel air blowing into her eyes from the CPAP machine. She was diagnosed with floppy eyelid syndrome and was instructed to stop the treatment regimen for DED and to sleep on her back. Lid taping or wearing a protective night mask/googles was recommended, and the CPAP machine was tightened to prevent air from escaping. She was also instructed to check for nocturnal lagophthalmos and to use an over-the-counter ointment at bedtime. She later reported that her symptoms quickly disappeared.

# Discussion

New diagnostic and treatment protocols are now available to aid in the differential diagnosis of DED and other OSDs. In 2017, the Tear Film & Ocular Society published an updated Dry Eye WorkShop (DEWS) report. The DEWS II panel defined DED as a "multifactorial disease of the ocular surface characterized by a loss of homeostasis of the tear film, and accompanied by ocular symptoms, in which tear film instability and hyperosmolarity, ocular surface inflammation and damage, and neurosensory abnormalities play etiological roles."<sup>49</sup> The diagnostic protocol in the DEWS II report recommends posing several questions to triage the suspicion of DED vs another OSD.<sup>50</sup> It then proceeds to give guidance on which diagnostic tests should be performed if DED is suspected and how to determine the primary DED subtype (ADDE or evaporative DED). Treatment and management recommendations take into account both disease etiology and severity.<sup>51</sup>

The Cornea, External Disease, and Refractive Society (CEDARS) also published its approach in 2017.<sup>52</sup> It bases treatment on diagnosis, separating DED into 4 categories according to the results of commonly used diagnostic assessments **(Figure 6)**. A fifth category addresses DED coconspirators/masqueraders, such as contact lens intolerance, floppy lid syndrome, and allergic conjunctivitis. Determining the type of DED leads to the selection of better tailored and more effective treatments.

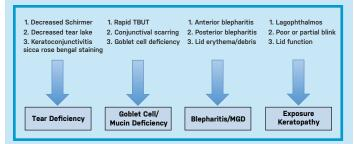

**Figure 6.** Categories of dry eye disease according to the diagnostic-based Cornea, External Disease, and Refractive Society approach<sup>52</sup> Abbreviations: MGD, meibomian gland dysfunction; TBUT, tear break-up time.

A comprehensive algorithm soon to be published by the Cornea Clinical Committee of the American Society of Cataract and Refractive Surgery uses an evidence-based approach to diagnose OSDs, including DED (C.E.S., unpublished data, 2018). The algorithm incorporates all the diagnostic tests available at the present time and their possible results to determine diagnosis and treatment of OSDs preoperatively in patients seeking refractive and cataract surgery.

# CONCLUSION

As the cases and discussions included in this program show, accurate diagnosis and effective treatment decisions are imperative in understanding DED. Clinicians should continue to gain a greater awareness of its prevalence, available diagnostic tools and treatments, and the existing guidelines (Table 5) and resources to achieve successful patient outcomes and satisfaction.

#### Table 5. Key Points to Remember About Dry Eye Disease

#### Understanding DED

- DED is a very common disorder that is often ignored and underdiagnosed by clinicians
- DED can be progressive, and consequences for the patient with DED are significant, with resultant chronic discomfort and loss of vision

#### **Diagnosing and Treating Classic DED**

- DED is often multifactorial
- Diagnostic and treatment guidelines and algorithms are available and serve as helpful resources to the clinician

#### Addressing DED Prior to Cataract Surgery

- It is essential to diagnose DED preoperatively; do not rush into surgery, and use caution with premium intraocular lenses
- Patient education is critical in managing expectation related to surgical outcomes and recovery

#### **Differential Diagnosis of DED**

- Symptoms suggestive of DED are often symptoms of other diseases, NOT of DED
- Diagnostic accuracy and treatment efficacy will increase through the use of an array of objective point-of-care tests and a directed examination

Abbreviation: DED, dry eye disease.

# REFERENCES

- 1. Schiffman RM, Walt JG, Jacobsen G, Doyle JJ, Lebovics G, Sumner W. Utility assessment among patients with dry eye disease. *Ophthalmology*. 2003;110(7):1412-1419.
- Buchholz P, Steeds CS, Stern LS, et al. Utility assessment to measure the impact of dry eye disease. Ocul Surf. 2006;4(3):155-161.
- 3. Nelson JD, Helms H, Fiscella R, Southwell Y, Hirsch JD. A new look at dry eye disease and its treatment. *Adv Ther.* 2000;17(2):84-93.
- 4. Rao SN. Topical cyclosporine 0.05% for the prevention of dry eye disease progression. *J Ocul Pharmacol Ther.* 2010;26(2):157-164.
- Bron AJ, Yokoi N, Gafney E, Tiffany JM. Predicted phenotypes of dry eye: proposed consequences of its natural history. *Ocul Surf.* 2009;7(2):78-92.
- Lienert JP, Tarko L, Uchino M, Christen WG, Schaumberg DA. Long-term natural history of dry eye disease from the patient's perspective. *Ophthalmology*. 2016;123(2):425-433.
- 7. Market Scope, LLC. 2016 Dry Eye Products Report: A Global Market Analysis for 2015 to 2021. St Louis, MO: Market Scope, LLC; 2016.
- 8. Paulsen AJ, Cruickshanks KJ, Fischer ME, et al. Dry eye in the Beaver Dam Offspring Study: prevalence, risk factors, and health-related quality of life. *Am J Ophthalmol.* 2014;157(4):799-806.
- 9. PR Newswire. Modern technology and a multi-screen lifestyle viewed as important factors in rising prevalence of dry eye disease. http://www.multivu.com/players/English/7893551-shire-dry-eye-diseaseawareness. Published October 17, 2016. Accessed February 9, 2018.
- Pew Research Center. Baby boomers retire. http://www.pewresearch.org/ fact-tank/2010/12/29/baby-boomers-retire. Published December 29, 2010. Accessed February 9, 2018.
- Kuranz S. Dry Eye Epidemiology. Burlington, MA: Decision Resources Group; 2015.

# **REFERENCES** (CONTINUED)

- Messmer EM, von Lindenfels V, Garbe A, Kampik A. Matrix metalloproteinase 9 testing in dry eye disease using a commercially available point-of-care immunoassay. *Ophthalmology*. 2016;123(11): 2300-2308.
- Rocha G, Gulliver E, Borovik A, Chan CC. Randomized, masked, in vitro comparison of three commercially available tear film osmometers. *Clin Ophthalmol.* 2017;11:243-248.
- Arita R, Fukuoka S, Morishige N. New insights into the morphology and function of meibomian glands. Exp Eye Res. 2017;163:64-71.
- Lemp MA, Crews LA, Bron AJ, Foulks GN, Sullivan BD. Distribution of aqueous-deficient and evaporative dry eye in a clinic-based patient cohort: a retrospective study. *Cornea*. 2012;31(5):472-478.
- Blackie CA, Coleman CA, Holland EJ. The sustained effect (12 months) of a single-dose vectored thermal pulsation procedure for meibomian gland dysfunction and evaporative dry eye. *Clin Ophthalmol.* 2016;10:1385-1396.
- Yokoi N, Komuro A, Maruyama K, Tsuzuki M, Miyajima S, Kinoshita S. New surgical treatment for superior limbic keratoconjunctivitis and its association with conjunctivochalasis. *Am J Ophthalmol.* 2003;135(3): 303-308.
- Lemp MA, Bron AJ, Baudouin C, et al. Tear osmolarity in the diagnosis and management of dry eye disease. Am J Ophthalmol. 2011;151(5):792-798.e1.
- Sullivan BD, Whitmer D, Nichols KK, et al. An objective approach to dry eye disease severity. *Invest Ophthalmol Vis Sci.* 2010;51(12):6125-6130.
   Sola CM, Ukagaria B, Wandruff CA, Charma A, Libura AD, Tagarilla
- 20.Saleh GM, Hussain B, Woodruff SA, Sharma A, Litwin AS. Tear film osmolarity in epiphora. Ophthal Plast Reconstr Surg. 2012;28(5):338-340.
- Liu A, Ji J. Omega-3 essential fatty acids therapy for dry eye syndrome: a meta-analysis of randomized controlled studies. *Med Sci Monit.* 2014;20: 1583-1589.
- Kim MJ, Stinnett SS, Gupta PK. Effect of thermal pulsation treatment on tear film parameters in dry eye disease patients. *Clin Ophthalmol.* 2017;11: 883-886.
- 23.Stevenson W, Chauhan SK, Dana R. Dry eye disease: an immune-mediated ocular surface disorder. Arch Ophthalmol. 2012;130(1):90-100.
- 24. Restasis 0.05% [package insert]. Irvine, CA: Allergan; 2017.
- 25.Zhong M, Gadek TR, Bui M, et al. Discovery and development of potent LFA-1/ICAM-1 antagonist SAR 1118 as an ophthalmic solution for treating dry eye. *ACS Med Chem Lett.* 2012;3(3):203-206.
- 26.U.S. Food and Drug Administration. FDA approves new medication for dry eye disease [press release]. https://www.fda.gov/NewsEvents/Newsroom/ PressAnnouncements/ucm510720.htm. Published July 12, 2016. Accessed February 12, 2018.
- 27. Shire Canada. Xiidra\*\* (lifitegrast ophthalmic solution 5%) approved by Health Canada to treat the signs and symptoms of dry eye disease [news release]. https://www.newswire.ca/news-releases/xiidra-lifitegrastophthalmic-solution-5-approved-by-health-canada-to-treat-the-signs-andsymptoms-of-dry-eye-disease-667833723.html. Published January 3, 2018. Accessed February 21, 2018.
- Sall K, Stevenson OD, Mundorf TK, Reis BL. Two multicenter, randomized studies of the efficacy and safety of cyclosporine ophthalmic emulsion in moderate to severe dry eye disease. *Ophthalmology*. 2000;107(4):631-639.
- Yüksel B, Bozdağ B, Acar M, Topaloğlu E. Evaluation of the effect of topical cyclosporine A with impression cytology in dry eye patients. *Eur J Ophthalmol.* 2010;20(4):675-679.
- Sheppard JD, Torkildsen GL, Lonsdale JD, et al; OPUS-1 Study Group. Lifitegrast ophthalmic solution 5.0% for treatment of dry eye disease: results of the OPUS-1 phase 3 study. *Ophthalmology*. 2014;121(2):475-483.
- Tauber J, Karpecki P, Latkany R, et al; OPUS-2 Investigators. Lifitegrast ophthalmic solution 5.0% versus placebo for treatment of dry eye disease: results of the randomized phase III OPUS-2 study. *Ophthalmology*. 2015;122(12):2423-2431.

- Holland EJ, Luchs J, Karpecki PM, et al. Lifitegrast for the treatment of dry eye disease: results of a phase III, randomized, double-masked, placebo-controlled trial (OPUS-3). *Ophthalmology*. 2017;124(1):53-60.
- Trattler WB, Majmudar PA, Donnenfeld ED, McDonald MB, Stonecipher KG, Goldberg DF. The Prospective Health Assessment of Cataract Patients' Ocular Surface (PHACO) study: the effect of dry eye. *Clin Ophthalmol.* 2017;11:1423-1430.
- Cetinkaya S, Mestan E, Acir NO, Cetinkaya YF, Dadaci Z, Yener HI. The course of dry eye after phacoemulsification surgery. *BMC Ophthalmol.* 2015;15:68.
- Yu Y, Hua H, Wu M, et al. Evaluation of dry eye after femtosecond laser– assisted cataract surgery. J Cataract Refract Surg. 2015;41(12):2614-2623.
- Cunningham DN, Whitley WO. The how and why of diagnosing dry eye. *Rev Optometry*. https://www.reviewofoptometry.com/article/the-how-and- why-of-diagnosing-dry-eye. Published March 15, 2016. Accessed February 12, 2018.
- 37. Lotemax [package insert]. Tampa, FL: Bausch & Lomb Incorporated; 2011.
- Luchs J. Efficacy of topical azithromycin ophthalmic solution 1% in the treatment of posterior blepharitis. *Adv Ther.* 2008;25(9):858-870.
- Epitropoulos AT, Matossian C, Berdy GJ, Malhotra RP, Potvin R. Effect of tear osmolarity on repeatability of keratometry for cataract surgery planning. J Cataract Refract Surg. 2015;41(8):1672-1677.
- Tutt R, Bradley A, Begley C, Thibos LN. Optical and visual impact of tear break-up in human eyes. *Invest Ophthalmol Vis Sci.* 2000;41(13):4117-4123.
- Montés-Micó R. Role of the tear film in the optical quality of the human eye. J Cataract Refract Surg. 2007;33(9):1631-1635.
- 42. Brissette AR, Bohm KJ, Starr CE. The utility of a normal tear osmolarity test in symptomatic patients. Poster presented at: 8th International Conference of the Tear Film & Ocular Surface Society; September 7-10, 2016; Montpellier, France.
- Hom MM, Nguyen AL, Bielory L. Allergic conjunctivitis and dry eye syndrome. Ann Allergy Asthma Immunol. 2012;108(3):163-166.
- Advanced Tear Diagnostics. Ocular IgE. http://www.advancedtear diagnostics.com/wp/doctors/ige/. Accessed February 12, 2018.
- Advanced Tear Diagnostics. Ocular lactoferrin. http://www.advancedtear diagnostics.com/wp/doctors/lactoferrin. Accessed February 12, 2018.
- 46. Advanced Tear Diagnostics. TearScan™ lactoferrin diagnostic test kit. https://advancedteardiagnostics.com/wp/wp-content/uploads/2016/04/Lf-Data-Sheet-TearScan-04262016.pdf. Accessed February 12, 2018.
- Advanced Tear Diagnostics. Ocular lactoferrin: dry eye syndrome. http://www.advancedteardiagnostics.com/wp/doctors/lactoferrin/des/. Accessed February 12, 2018.
- Bausch & Lomb Incorporated. Doctor's Rx allergy formula: ocular allergy diagnostic system. http://www.bausch.com/ecp/our-products/diagnostics/ ocular-allergy-diagnostic-system. Accessed February 12, 2018.
- 49. Craig JP, Nichols KK, Akpek EK, et al. TFOS DEWS II definition and classification report. *Ocul Surf*. 2017;15(3):276-283.
- Wolffsohn JS, Arita R, Chalmer R, et al. TFOS DEWS II diagnostic methodology report. Ocul Surf. 2017;15(3):539-574.
- 51. Jones L, Downie LE, Korb D, et al. TFOS DEWS II management and therapy report. *Ocul Surf.* 2017;15(3):575-628.
- Milner MS, Beckman KA, Luchs JI, et al. Dysfunctional tear syndrome: dry eye disease and associated tear film disorders – new strategies for diagnosis and treatment. *Curr Opin Ophthalmol.* 2017;27(suppl 1):3-47.

